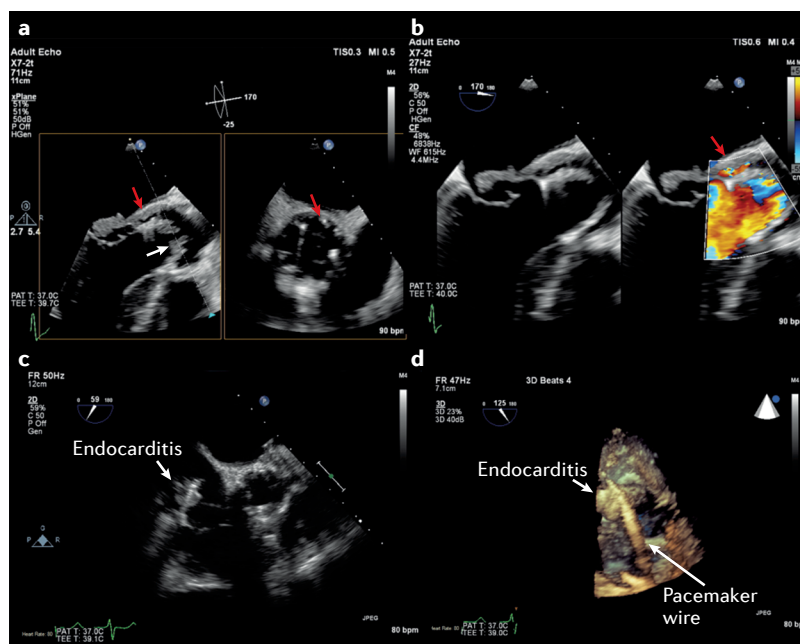




Supplementary figure 2 | **Echocardiographic features of infective endocarditis demonstrated using transoesophageal echocardiography. a,b** | Aortic prosthetic endocarditis showing leaflet thickening (white arrow) and root abscess (red arrows). Lower panels: device-related endocarditis, with vegetations (endocarditis) associated with an atrial pacing wire. Midoesophageal right ventricular inflow–outflow view on **c** | 2D and **d** | 3D imaging.