Patient#11 (ERMS)



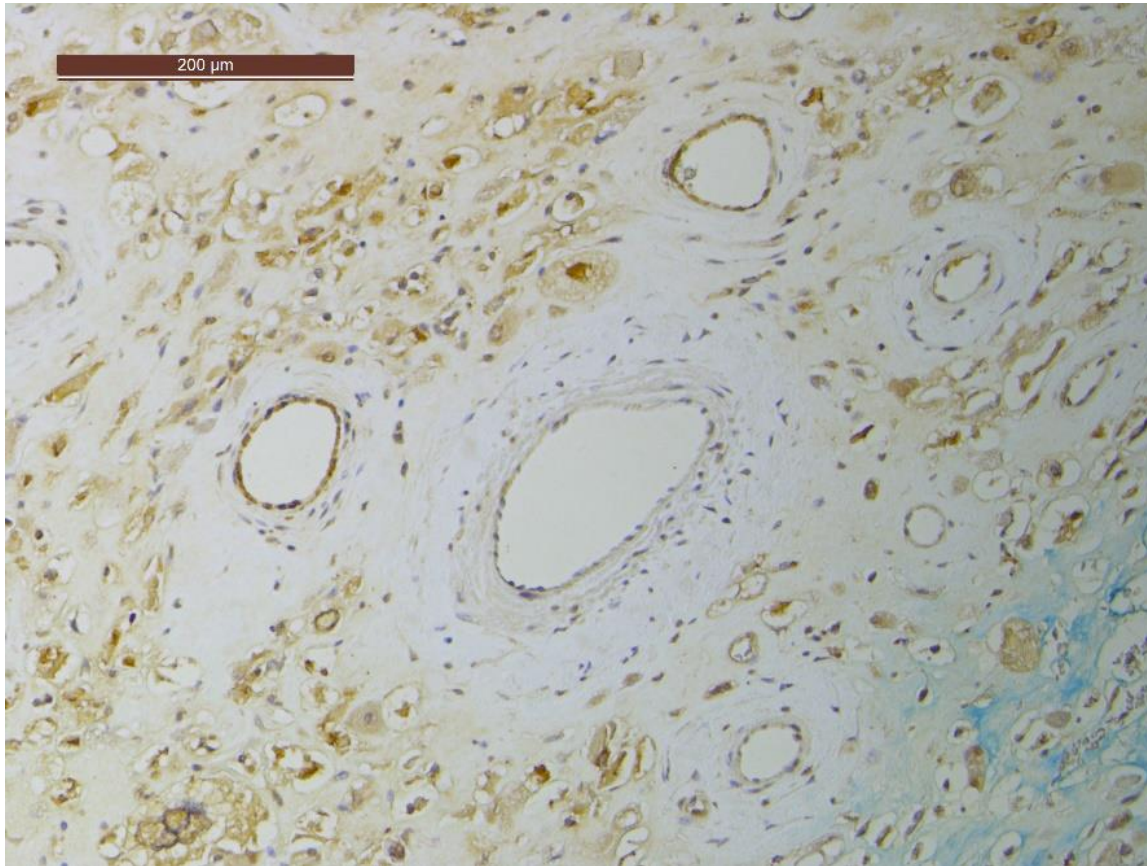

Patient#12 (ARMS)



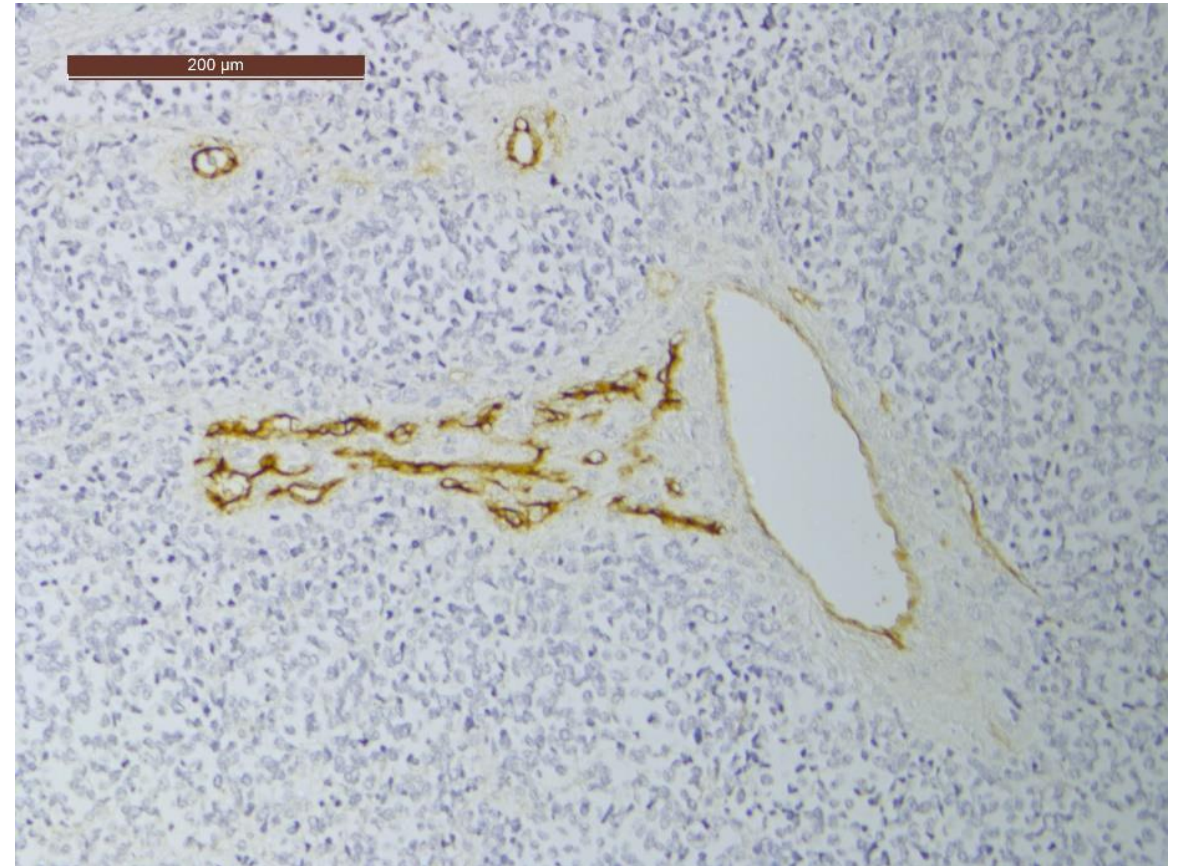

Supplemental Fig. 1: Immunostaining of CD105 for ERMS and ARMS. Magnification x 200.

The Pictures show that CD105 is specifically associated with new small developing vessels compared to large vessels in rhabdomyosarcoma.